

Turner Syndrome: 45,X

- Incidence 1:4,000
- Lymphedema, narrow nails
- Webbed neck; nuchal cystic hygroma on prenatal ultrasound
- Wide-spaced nipples, cubitus valgus
- Near normal intellectual function
- Ovarian dysgenesis, amenorrhea
- Short stature

Neonate with severe webbed neck, loose skin and lymphedema.



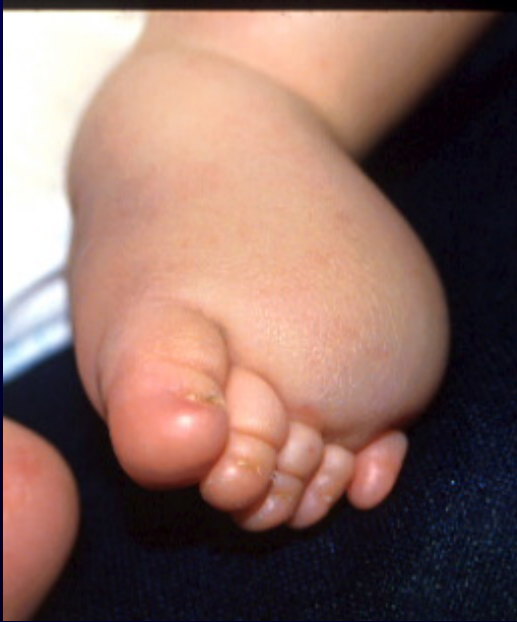

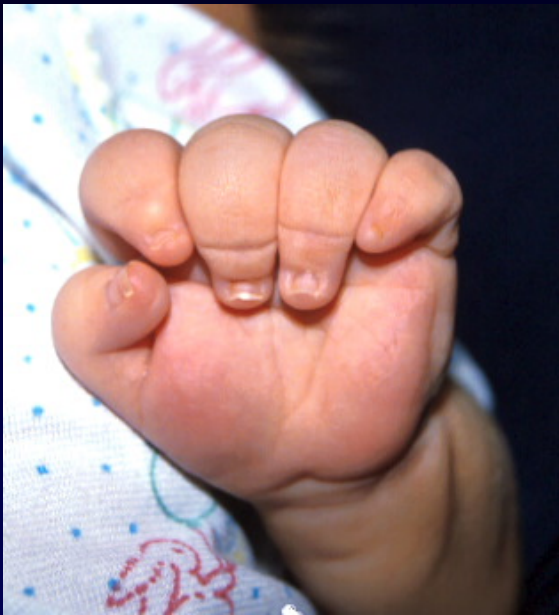

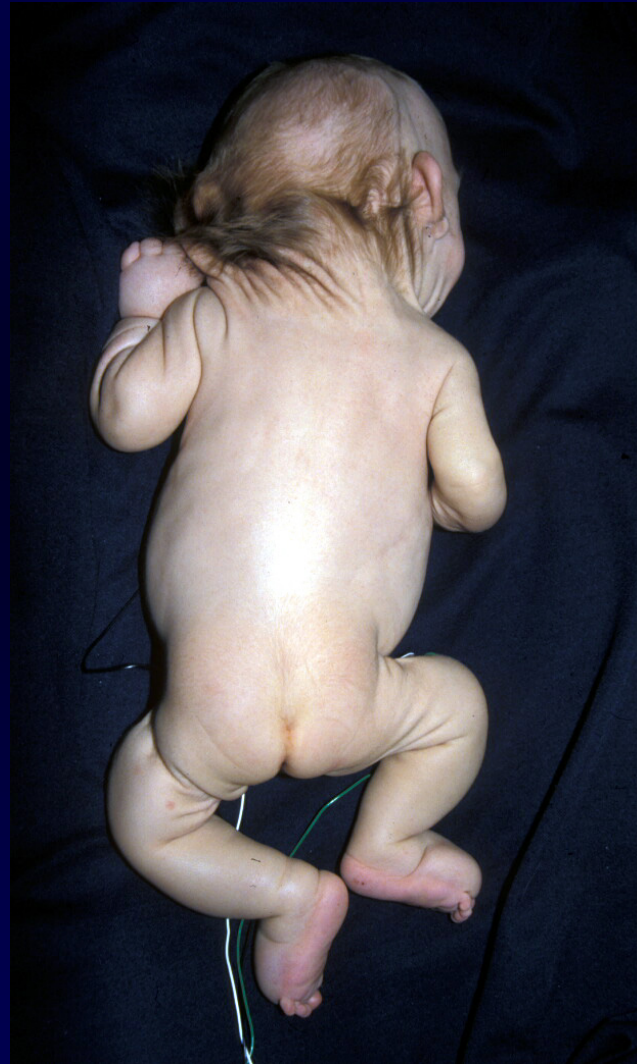

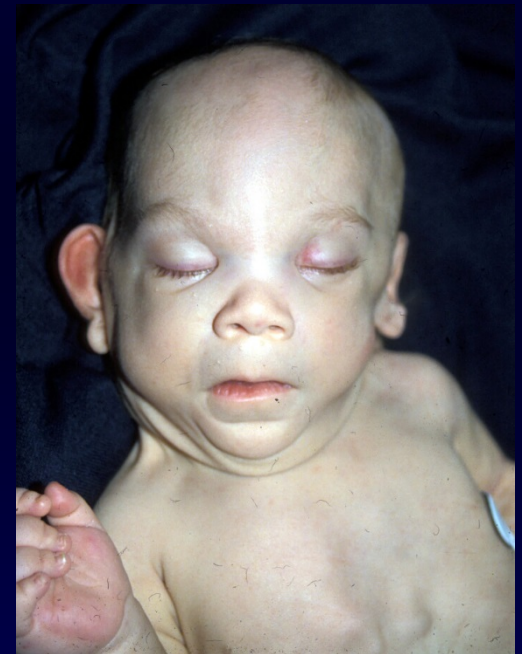

Facial appearance can show minor anomalies but is generally normal except when webbed neck is prominent.



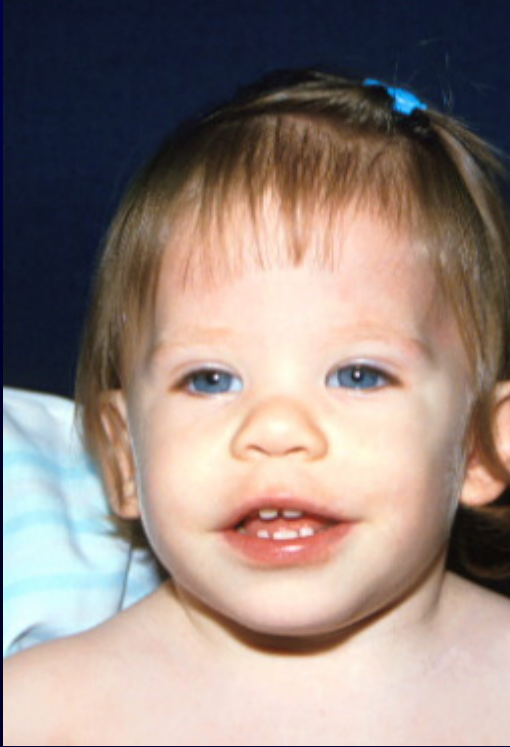

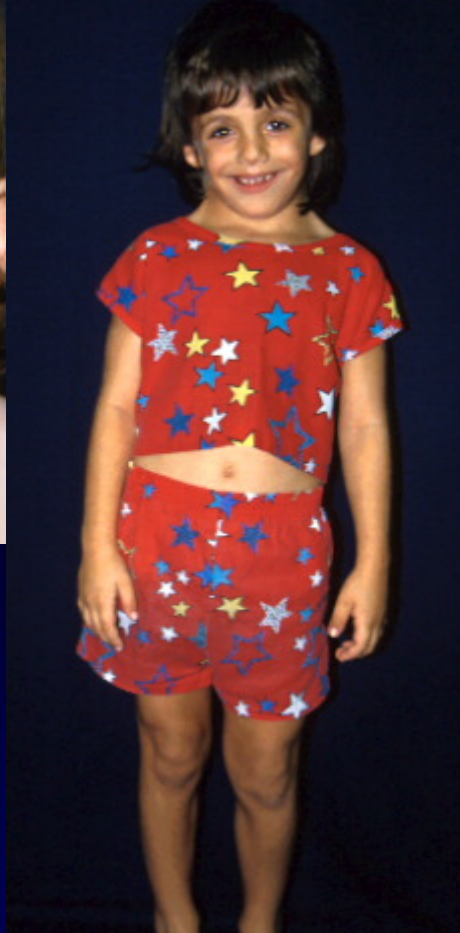

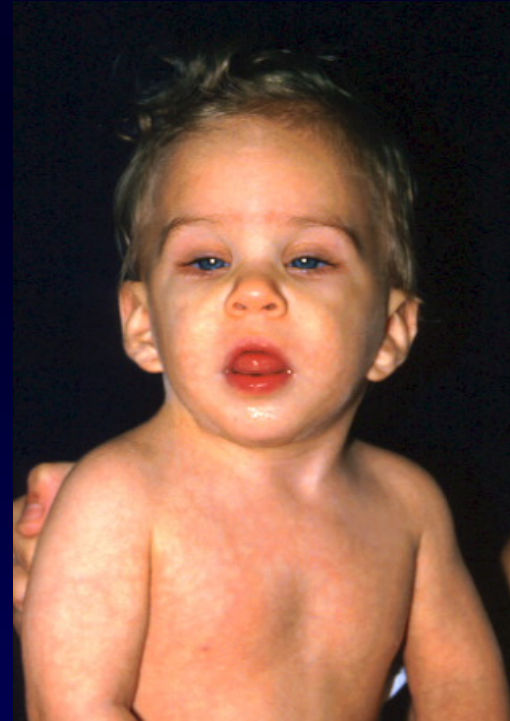

Many variations in neonatal Turner syndrome. Many affected babies are never diagnosed because no problem is suspected.



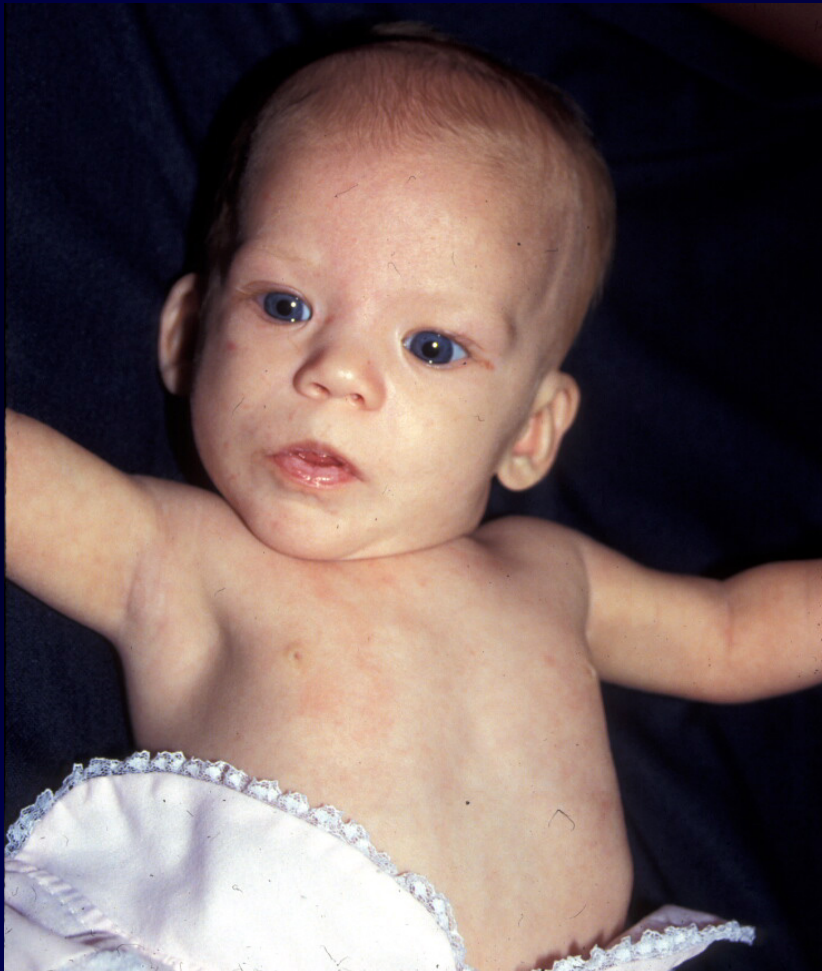

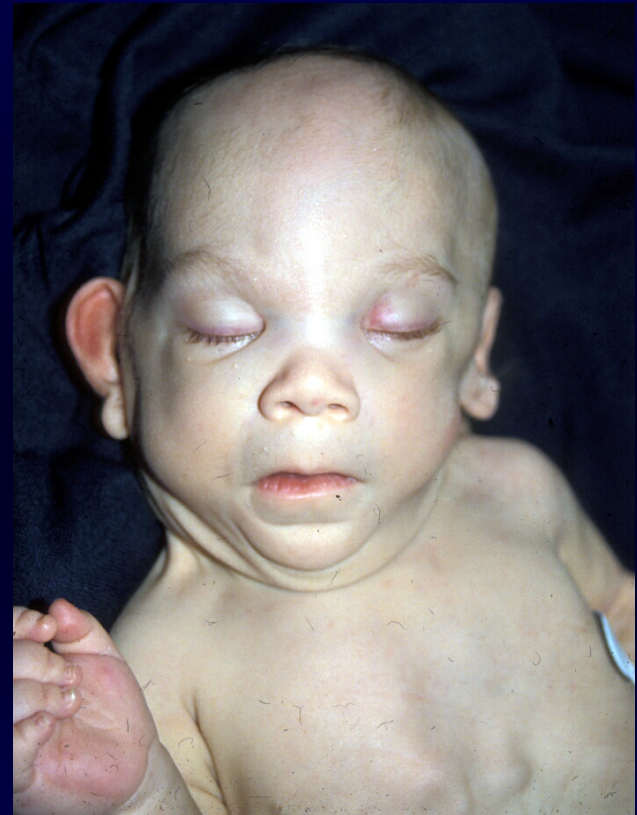

Turner Syndrome Can Present:

- Neonatal webbed neck
- Neonatal lymphedema
- Short stature at any point in childhood
- FTT with dysmorphic traits
- Primary amenorrhea
- Failure to develop secondary sexual characteristics
- Coincidental finding